

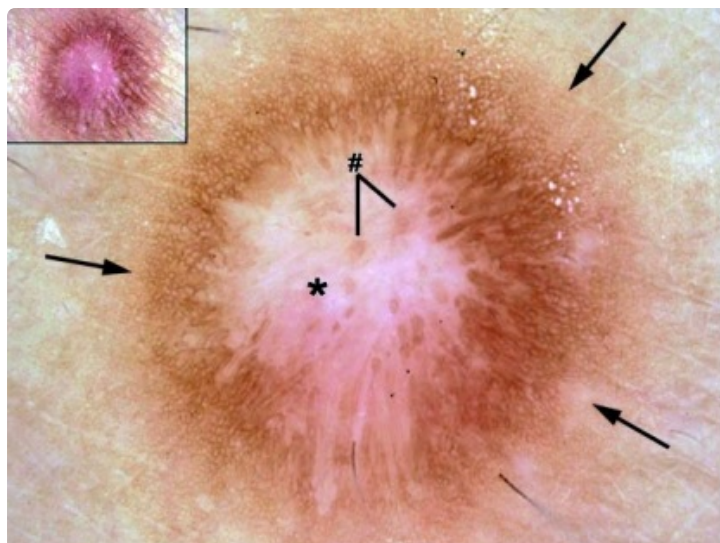


Fig. V.2.1. A central white scar-like patch (*asterisk*) surrounded by a delicate pigmented network (*arrow*). Some brown globules are present in the central area of the dermatofibroma (#).



Dermatofibroma Histiocytoma Although normal [Get more info](#) DFs are conveniently identified both clinically and histologically, the presence of variants can complicate diagnosis and might call for biopsy verification. A dermatofibroma, likewise referred to as a benign fibrous histiocytoma, is a typical, benign, and scar-like nodule. They usually show up on the legs and have a greater occurrence in females. Generally, you don't require to bother with them. But if they hurt, bleeding, or aggravated, reveal your physician. They can freeze or cut them off or use a mild electric existing to eliminate them.

Concerning Fairview Dermatology

- People typically want a basic answer to dermatofibroma triggers, but the reality is much more nuanced.
- Dermoscopy and acknowledgment of distinct histological markers are valuable devices in this procedure.
- One of the most typical dermoscopic pattern is a main white area bordered by a faint pigment network.
- That said, no online post can replace an in-person medical assessment.
- Though generally solitary, in some individuals numerous dermatofibromatous lumps might be present.

Oftentimes, a dermatofibroma appears to appear after a minor trigger, and in others, there's no evident cause in all. At the Thomas Facility, your assessment is consultant-led and calm, with a concentrate on exact diagnosis and natural-looking results where therapy is appropriate. Discover just how electrical engineering supports calibration precision, tool dependability, and individual security in important medical care applications. That's why any unusual or altering sore is entitled to expert evaluation. While you need to not stress, you likewise should not disregard concerning indicators.

Rsvp For Eye Treatments In-person Lunch & Find Out

Direct exposure to UV light can aggravate scars, as a result it is crucial to secure the location from the sunlight. A dermatofibroma is a skin growth made up of oblong cells appearing similar to histiocytes or pin cells. Consequently it is likewise called an usual fibrous histiocytoma in one of the most regularly observed type. Treatment is seldom necessary for dermatofibromas, as some go away with time. Nonetheless, if treatment or removal is necessary or preferred, there are a couple of manner ins which it can be done. DF is a typical benign skin sore that is usually asymptomatic however can offer with scientific and histological manifestations. Although

the specific root cause of DF remains debated, evidence suggests that factors like local trauma and inflammatory actions play a role in its beginning. The presence of a number of versions makes complex diagnosis and highlights the significance of histological confirmation to distinguish DF from malignant mimickers. Atypical patterns consist of erythema, bluish-green discoloration at the center, and chrysalis appearances. Dermatofibromas are normally singular but might occur in bigger numbers. Atypical and unusual discussions may likewise take place in dermatofibroma. When more than 15 exist, which is rare, multiple dermatofibromas are said to be present.

Is dermatofibroma a cyst?

Dermatofibroma is a common benign mesenchymal skin growth. Sweat duct cyst is an uncommon benign lesion having squamous and glandular cells. We report a rare instance of a dermatofibroma bordering a sweat air duct cyst of the shin.

Lots of people will certainly as a matter of fact have numerous dermatofibromas. A medical professional can detect a dermatofibroma aesthetically throughout a physical evaluation. No special screening is called for unless there are worries that the area concerned might be cancerous and for that reason not a dermatofibroma. Treatment is not essential unless it is creating discomfort or remains in an area in which it continues to get injury that creates bleeding or pain. They typically do not expand significantly, although they might darken slightly gradually. Basically, your body may panic while healing, producing a firm collection of fibrous tissue under the skin. In case of doubt, immunohistochemical discoloration is used to verify the medical diagnosis. For more information or to schedule a skin exam, please get in touch with Beauty Dermatology.