

Skin Cancer Cells Avoidance & Screening If you're worried about a spot of skin, we can examine it. A Mohs specialist commonly becomes involved when your regular skin doctor refers you after locating and identifying a sort of skin cancer cells that reacts well to Mohs surgery. Mohs micrographic surgical procedure is a specialized, very efficient technique utilized to get rid of certain kinds of skin cancer cells while protecting as much healthy tissue as feasible. It is done by dermatologists who have actually advanced training in this treatment. Count on your skin to specialists who understand the importance of every test-- whether it's a spot check vs skin test, we've obtained you covered. At Chang Dermatology & Skin Clinic in Virginia Coastline, VA, we take early detection seriously and customize every exam to your certain needs.

What Do Precancerous Skin Growths Look Like?

For this group, annual skin tests are the typical method. While it's worrying to discover a new place or mole, the reality is that it doesn't always indicate you have skin cancer cells. Most skin developments never ever create a health issue or progression to cancer cells.

How do I recognize if a skin lesion is cancer cells?

A sore that doesn't recover after a couple of weeks, or one that seems to recover and then returns. It may bleed, exude or crust over. A spot of skin that's a various color and becomes darker or adjustments color. A level pink/red or brown-colored spot or bump that might appear like a mark.

TABLE 44-2

Primary and Secondary Skin Lesions (continued)

Cyst 	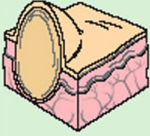 Elevated, encapsulated, fluid-filled or semisolid mass originating in the subcutaneous tissue or dermis, usually 1 cm or larger. Examples Varieties include sebaceous cysts and epidermoid cysts.	Crust 	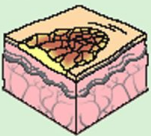 Dry blood, serum, or pus left on the skin surface when vesicles or pustules burst. Can be red-brown, orange, or yellow. Large crusts that adhere to the skin surface are called scabs. Examples Eczema, impetigo, herpes, or scabs following abrasion.
Atrophy 	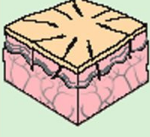 A translucent, dry, paper-like, sometimes wrinkled skin surface resulting from thinning or wasting of the skin due to loss of collagen and elastin. Examples Striae, aged skin.	Ulcer 	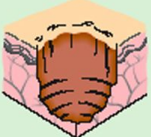 Deep, irregularly shaped area of skin loss extending into the dermis or subcutaneous tissue. May bleed. May leave scar. Examples Decubitus ulcers (pressure sores), stasis ulcers, chancres.
Erosion 	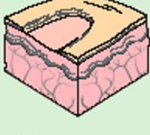 Wearing away of the superficial epidermis causing a moist, shallow depression. Because erosions do not extend into the dermis, they heal without scarring. Examples Scratch marks, ruptured vesicles.	Fissure 	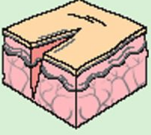 Linear crack with sharp edges, extending into the dermis. Examples Cracks at the corners of the mouth or in the hands, athlete's foot.
Lichenification 	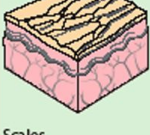 Rough, thickened, hardened area of epidermis resulting from chronic irritation such as scratching or rubbing. Example Chronic dermatitis.	Scar 	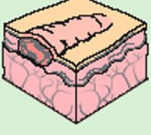 Flat, irregular area of connective tissue left after a lesion or wound has healed. New scars may be red or purple; older scars may be silvery or white. Examples Healed surgical wound or injury, healed acne.
Scales 	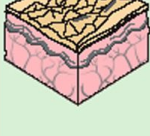 Shedding flakes of greasy, keratinized skin tissue. Color may be white, gray, or silver. Texture may vary from fine to thick. Examples Dry skin, dandruff, psoriasis, and eczema.	Keloid 	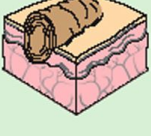 Elevated, irregular, darkened area of excess scar tissue caused by excessive collagen formation during healing. Extends beyond the site of the original injury. Higher incidence in people of African descent. Examples Keloid from ear piercing or surgery.

Healing varies depending upon the size and place of the treated location, but the majority of people experience a relatively smooth recovery procedure. At Winship, we offer a myriad of programs and solutions as component of

our thorough team technique to assist you from your first visit through treatment and beyond. TUHS neither offers nor manages the arrangement of healthcare. All healthcare is given by its member organizations or independent healthcare providers affiliated with TUHS member organizations.

- This may include a brand-new mole, an area that's altered in look, or an area that's come to be itchy, agonizing, or hasn't healed effectively.
- When a dermatology expert examines the lesion, they may do a biopsy to establish the diagnosis and whether Mohs surgical treatment is one of the most appropriate treatment.
- Kaposi's sarcoma is a malignant skin lump lesion that is an attribute of up to 20% of all male AIDS (Gotten Immune Shortage Syndrome) clients.
- Skin cancer cells, especially melanoma, can be serious if left neglected.
- And while numerous sorts of skin cancer spread slowly and are a lot more easily gotten rid of and treated, cancer malignancy is various.
- We have an energetic medical science study program and often look for volunteers to participate in clinical tests.

What Will I Appear Like After The Cancerous Growth Is Removed?

We'll remove a part of the influenced skin tissue to identify if it's malignant and what type of cancer it is. Higher stage cutaneous squamous cell carcinoma and melanoma clients have lower survival prices. Basal cell cancer that has actually spread out can reduce your lifestyle, but most people that are treated have a normal life expectancy. Check out a dermatologist if a sore adjustments in size, form, or color, comes to be scratchy, bleeds, or doesn't recover after a number of weeks. We can either comfort them it's all right, or we can make a prepare for the trouble before proceeding with the rest of the exam. Skin cancer cells threat variables differ by person, and your testing schedule must show that. You will either become a dress or stay in your undergarments while we meticulously examine your skin. If we see something concerning, we may suggest a biopsy that day or at a follow-up see. That is why our team at Suncoast Skin Solutions motivates people to obtain screened for skin cancer before they notice a problem. Their flaky surface area and propensity to gather make them distinct. If the results are positive for a melanoma, we will [Wrinkle Reduction at Lipo Freeze 2U York](#) certainly bring you in for more treatment. It is essential to maintain your appointment and not hold off more conferences with your dermatologic surgeon, as cancer malignancy can come to be aggressive and spread quickly. The skin biopsy procedure is normally quick in the skin doctor's office. After cleansing the area, the service provider will inject a local anesthetic to numb the skin. When the example is taken, the site might be gathered stitches or covered with a bandage, depending on the size and type of biopsy. Bacterial, viral, or fungal infections can create lesions like warts, cold sores, or ringworm. Then likewise attracted a difference between diagnosis and situation monitoring. Modern dermatology utilizes sophisticated modern technology to enhance diagnostic precision and individual results. Proper prep work ensures your assessment is thorough and effective. Cutaneous lymphoma or lymphoma of the skin is a rare sort of non-Hodgkin lymphoma that occurs in T cells (or T lymphocytes) existing in the layers of our skin. If you have actually been detected with cutaneous lymphoma, our professionals in lymphoma are ready to help you.

The background of the entire page is a close-up photograph of a woman's back and shoulder. She has blonde hair and is wearing a grey halter-neck top. A prominent, dark, raised skin tag is visible on her left shoulder blade. Several smaller, fainter skin tags are scattered across her back and shoulder.

SKIN TAGS: CAUSES & HOW TO REMOVE THEM